Dissection d'un poumon de mouton



Coupe transversale du poumon



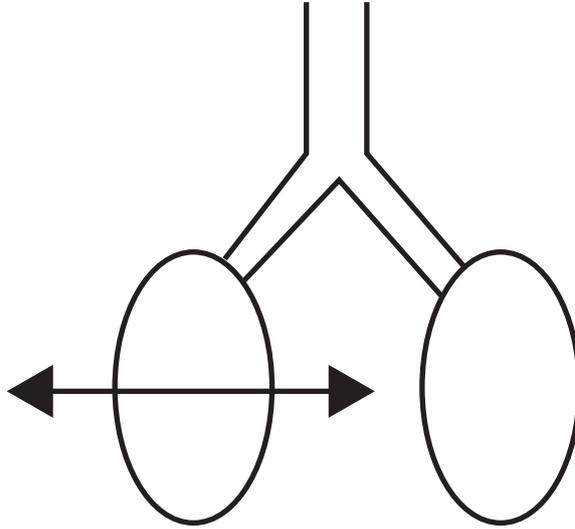

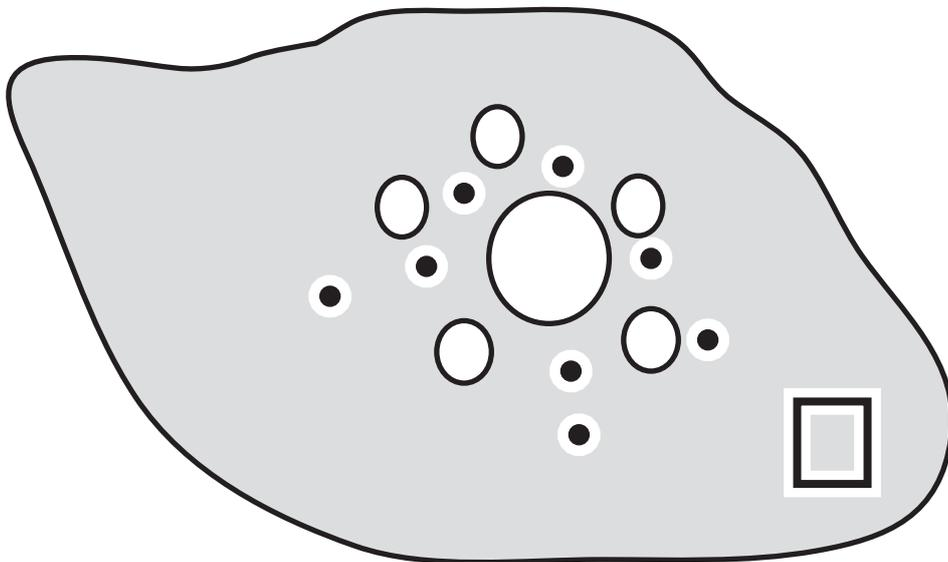

bronche



bronchiole



vaisseaux sanguins



Zoom voir page 2



Coupe du poumon observé au microscope (x150)



Braille representation of the grey legend box. *Paroi de l'alvéole pulmonaire*



Braille representation of the white legend box. *Air alvéolaire*



Braille representation of the black circular legend box. *Capillaire sanguin*



Braille representation of the arrow legend box. *Passage du dioxygène*



Flèches à découper et à placer sur le schéma

