langue



palais osseux



glandes salivaires



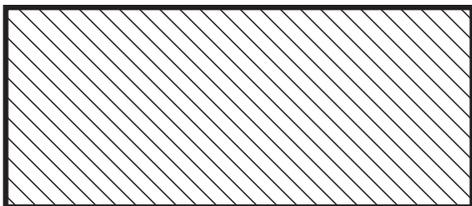

trachée artère



épiglotte



p: pharynx

luette

Les organes de l'appareil digestif inférieurs

Les organes de l'appareil digestif inférieurs

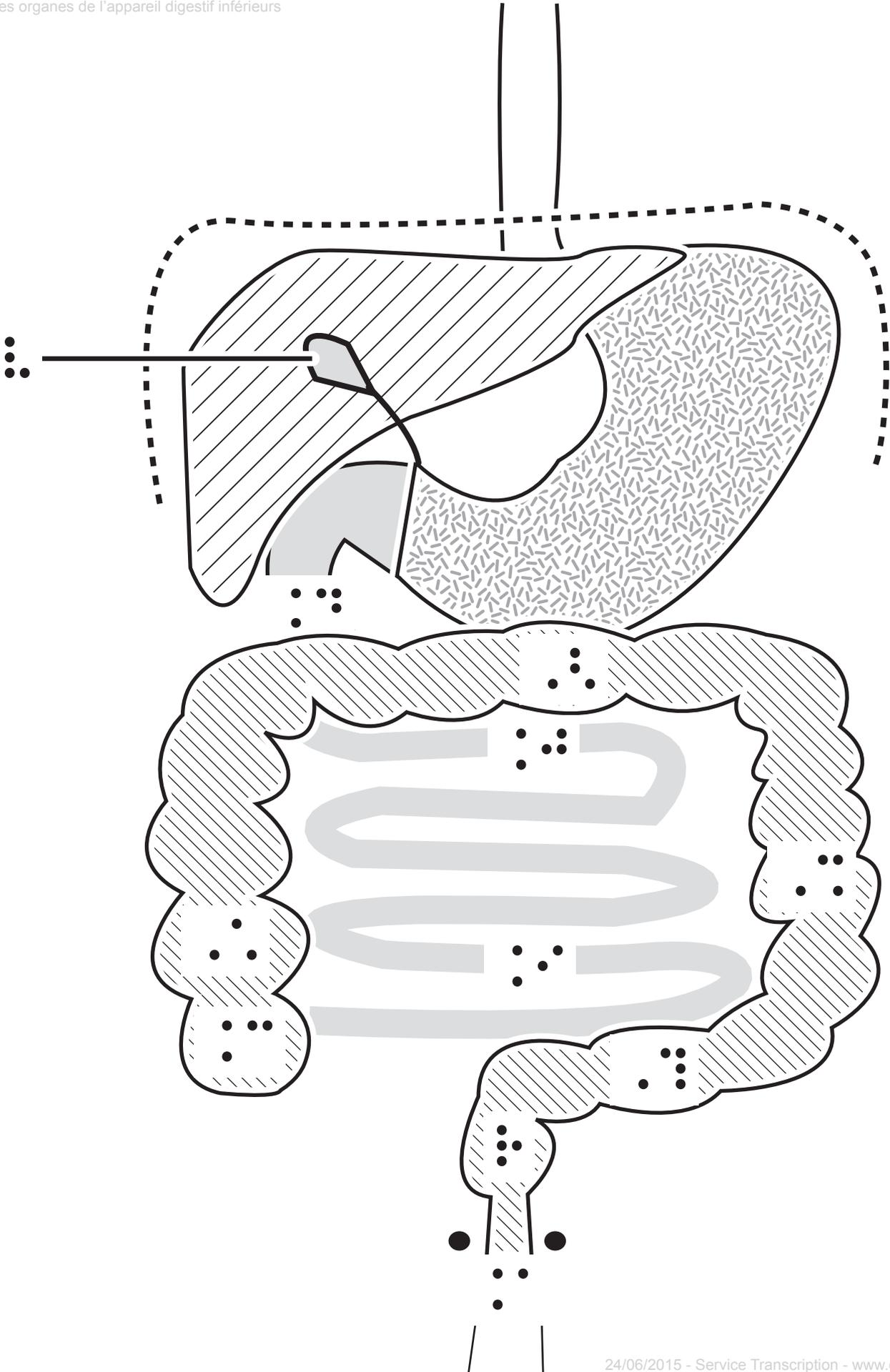

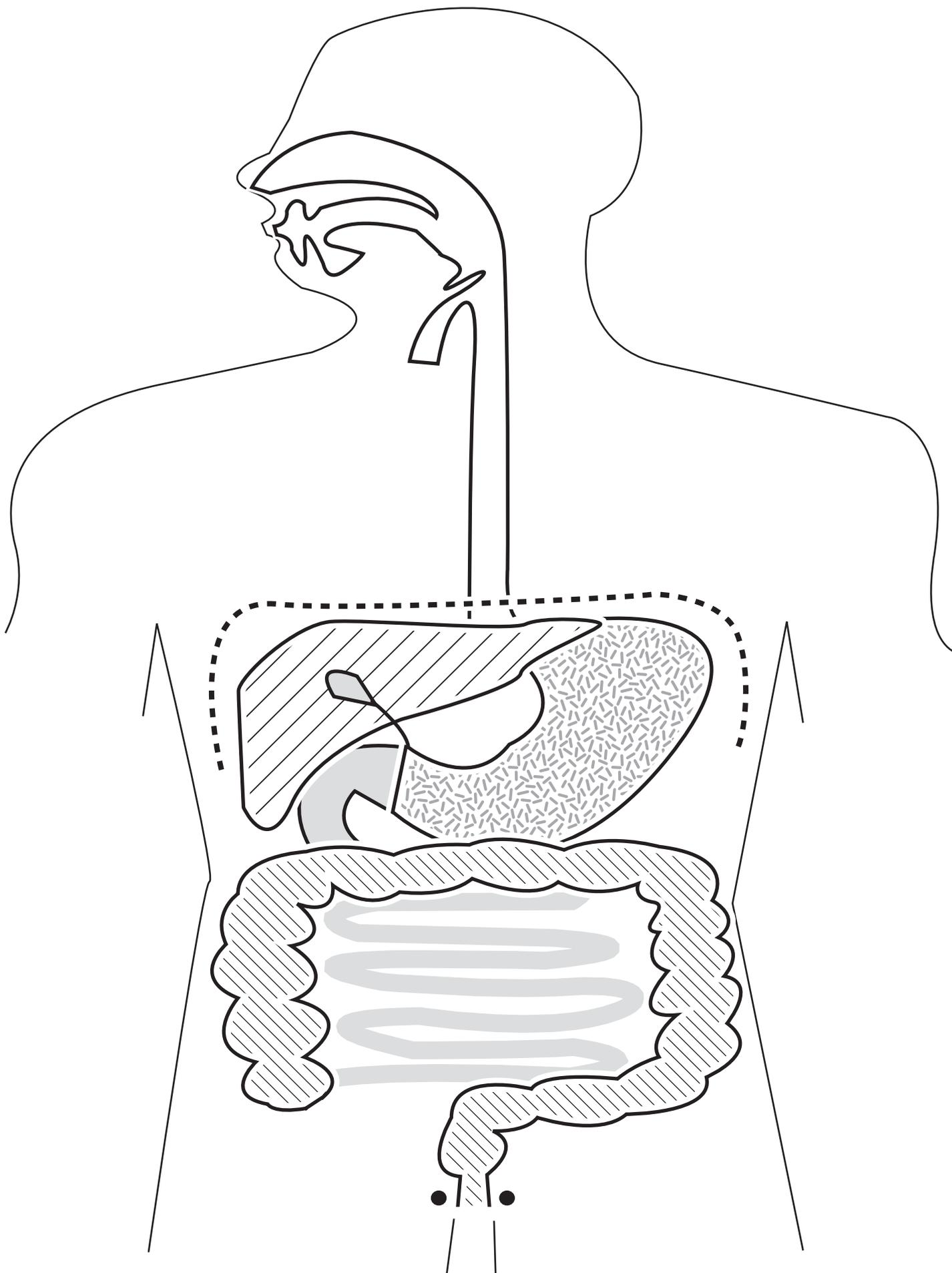

Les organes de l'appareil digestif supérieurs

Les organes de l'appareil digestif supérieurs

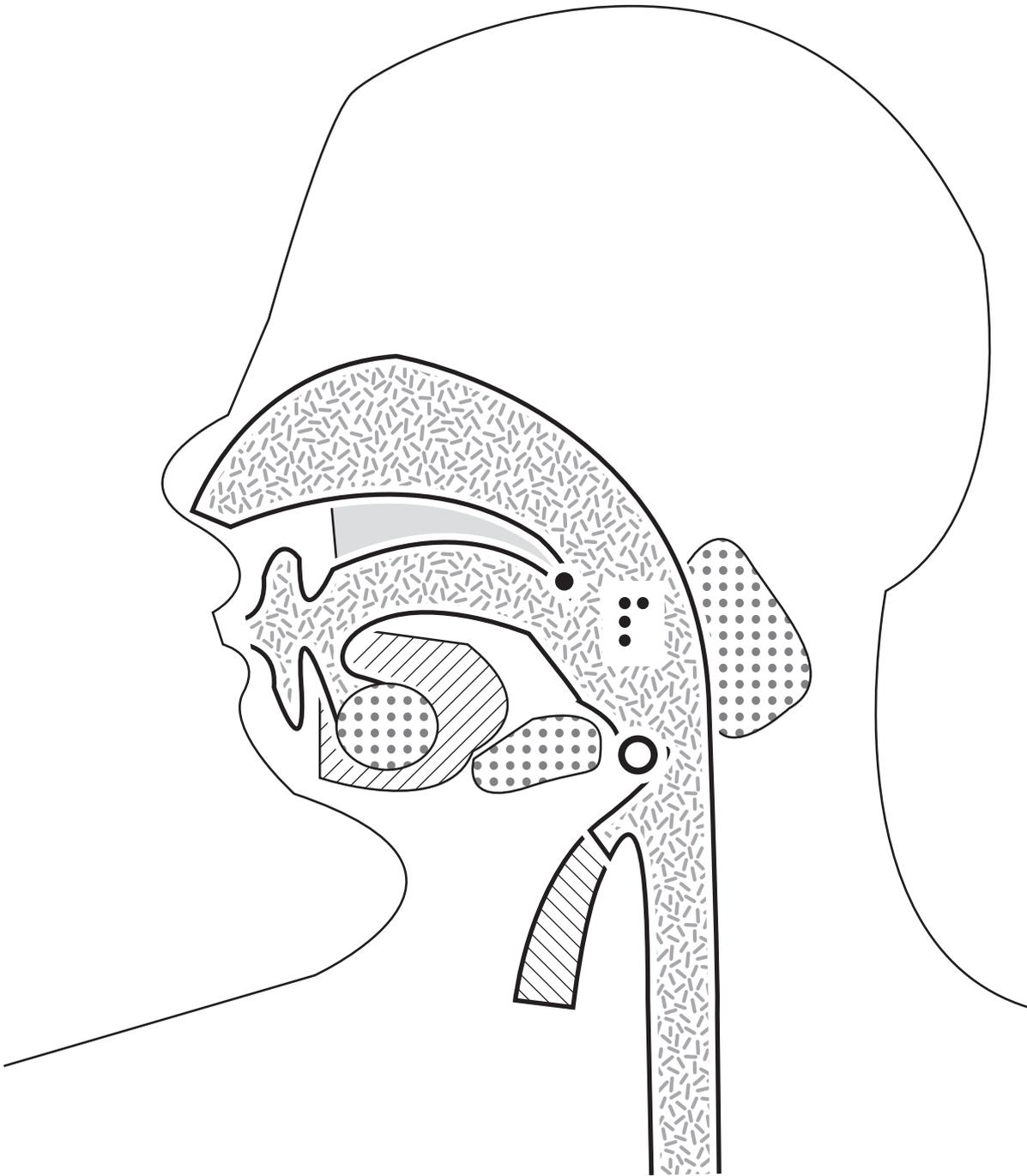

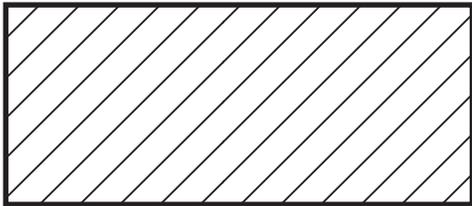

foie



estomac



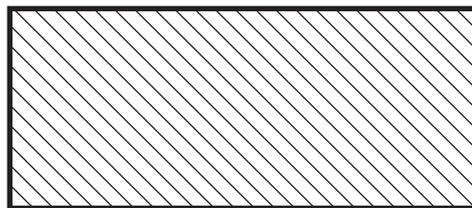

côlon:
 1) ascendant
 2) transverse
 3) descendant
 4) sigmoïde



intestin grêle:
 D: duodénum 1ère partie
 J: jéjunum 2ème partie
 I: iléon 3ème partie

sphincter anal

diaphragme

C: caecum
 r: rectum
 v: vésicule biliaire
 A: anus

sphincter anal



diaphragme

C: caecum
 r: rectum
 v: vésicule biliaire
 A: anus