Observation de cellules épidermiques d'une écaille de bulbe d'oignon rouge montées dans de l'eau légèrement salée.

4. Paroi cellulosique



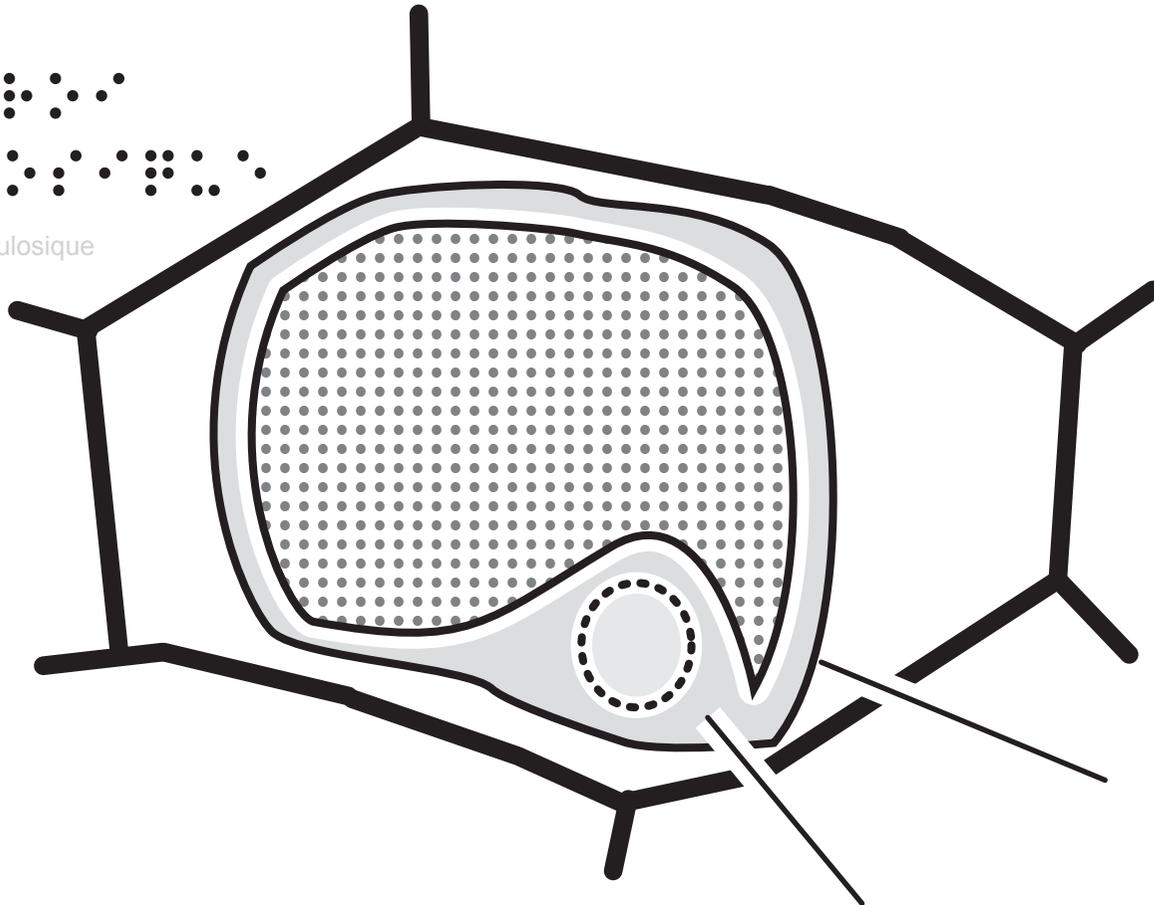

3. Membrane plasmique



1. cytoplasme



2. noyau



5. vacuole

Cellules d'épithélium buccal humain

A. Cellules d'épithélium buccal humain

