La dentition d'un enfant de 5 ans



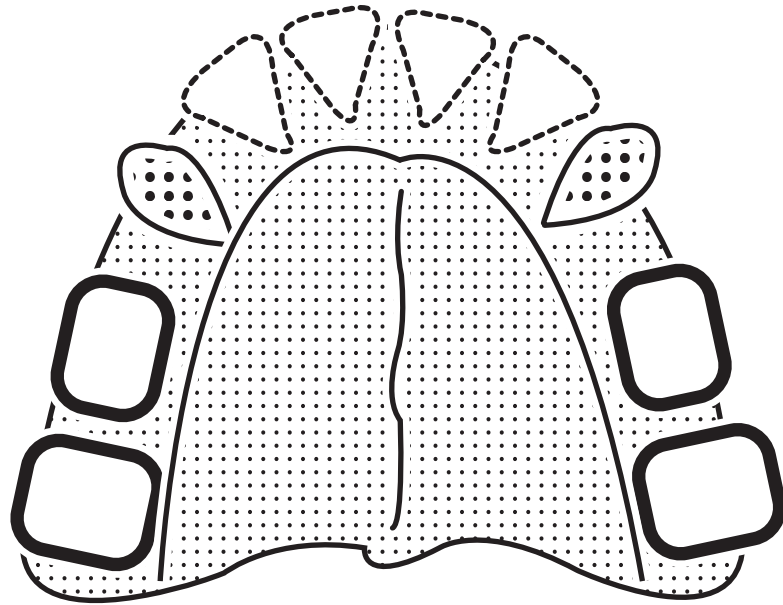

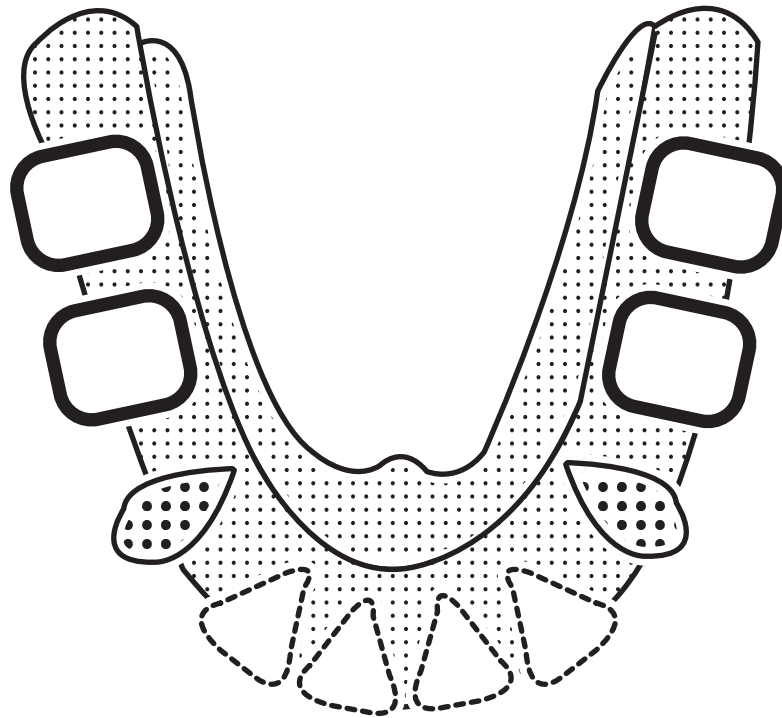

molaire

canine



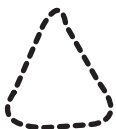

incisive

La dentition d'un enfant de 7 ans



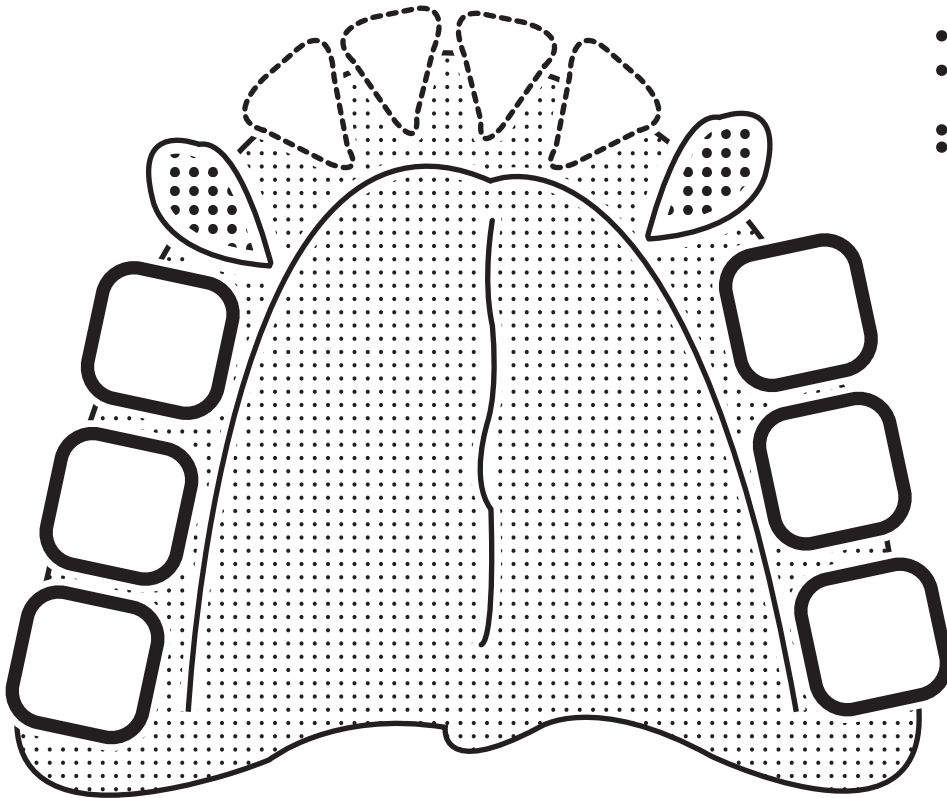

La dentition d'un enfant de 7 ans

mâchoire supérieure



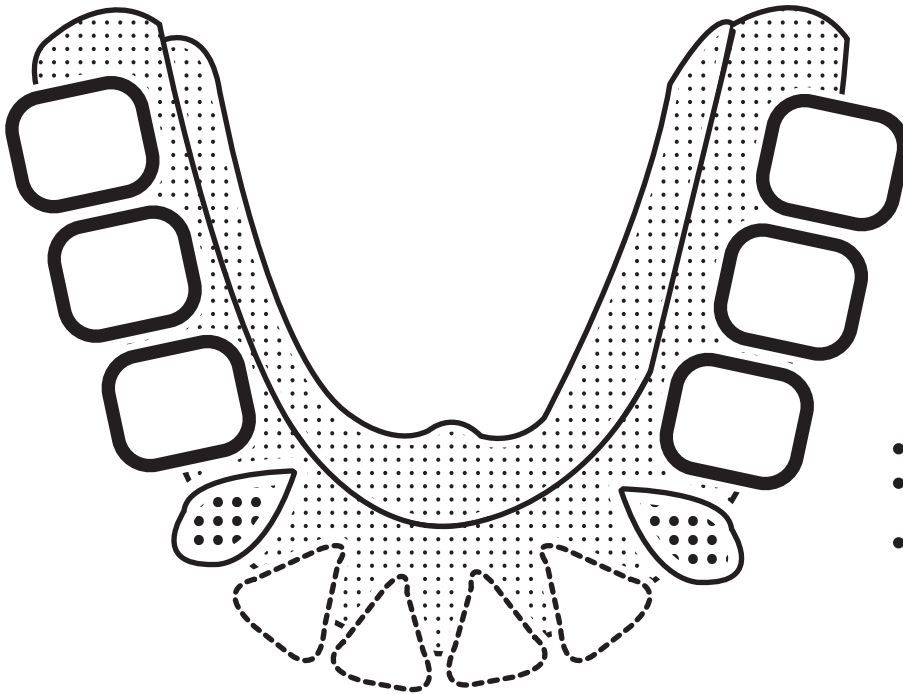

La dentition d'un enfant de 7 ans

mâchoire inférieure



molaire



canine



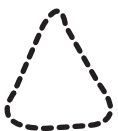

incisive



La dentition d'un adulte



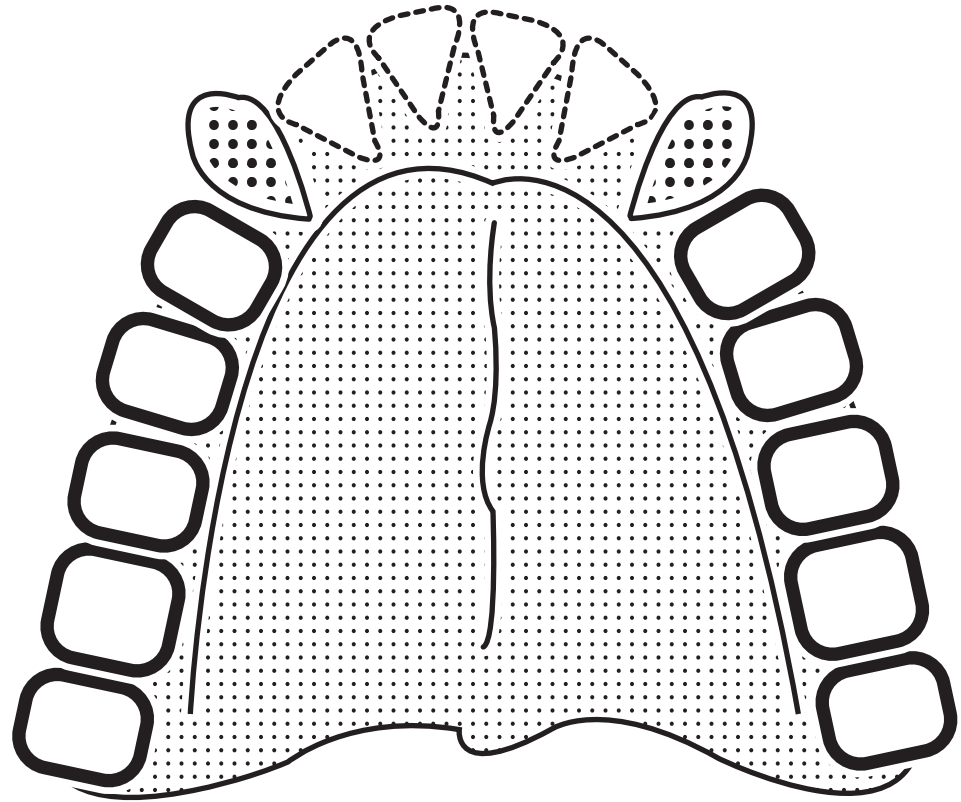

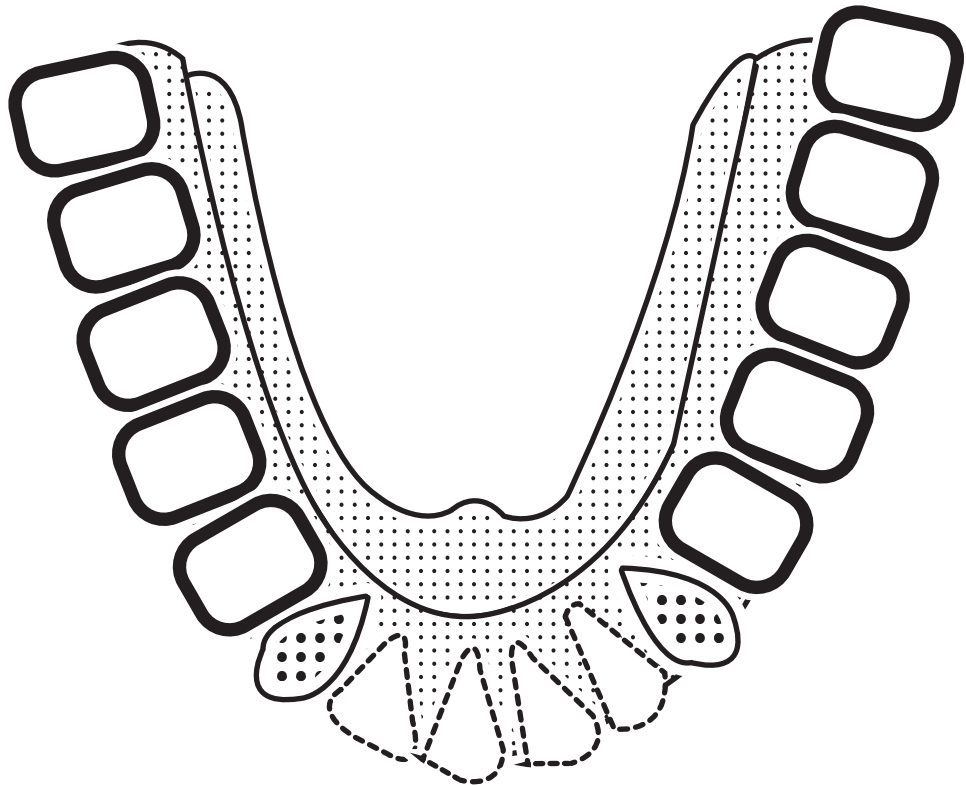

molaire



canine



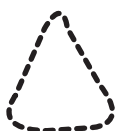

incisive