La dentition d'un enfant de 5 ans



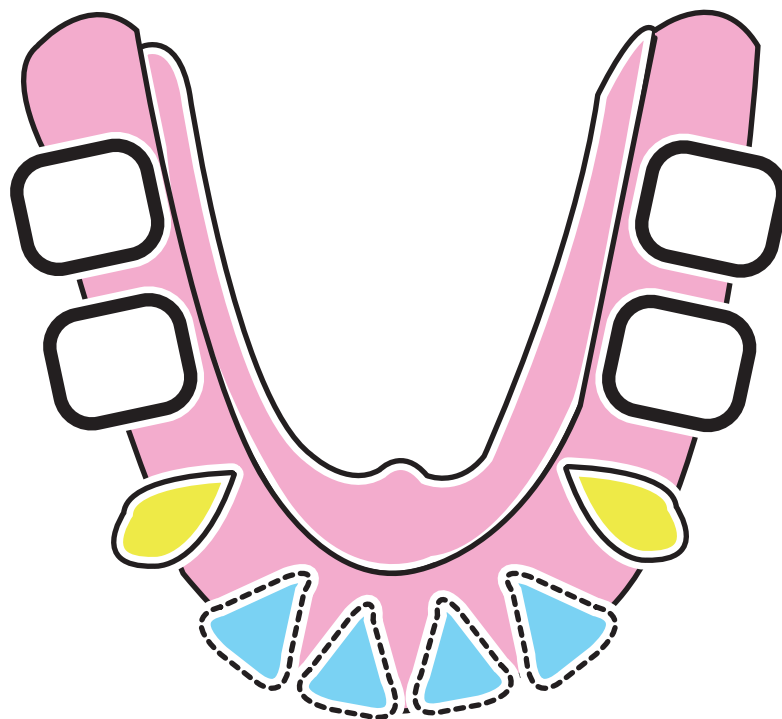

molaire



canine



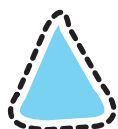

incisive

La dentition d'un enfant de 7 ans

mâchoire
supérieure



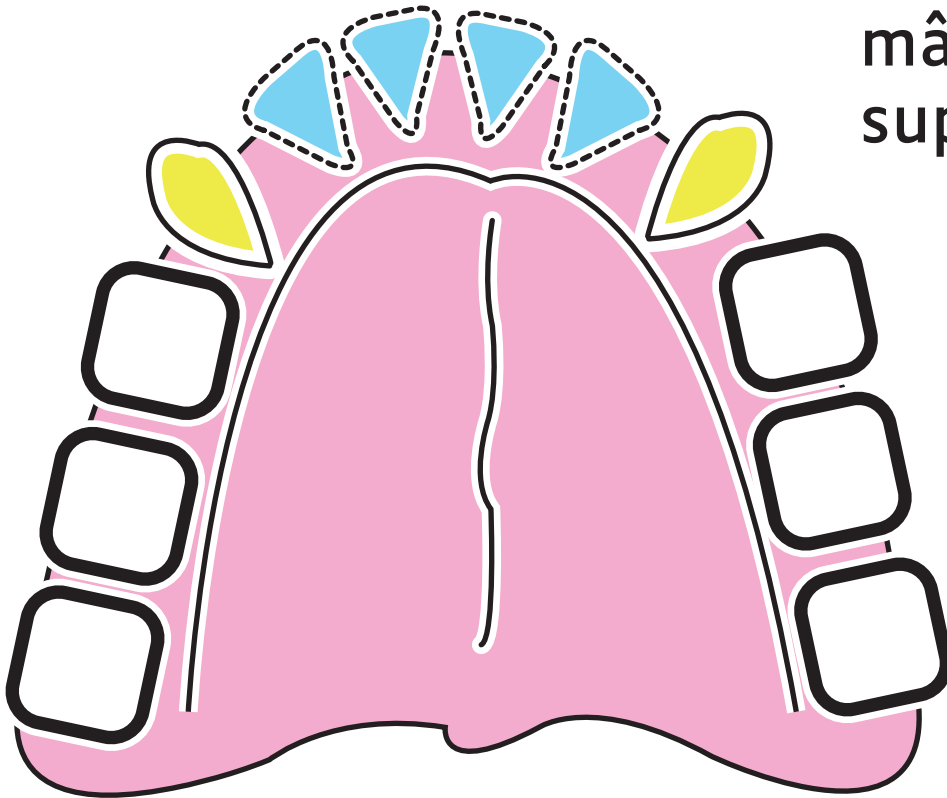

mâchoire
inférieure



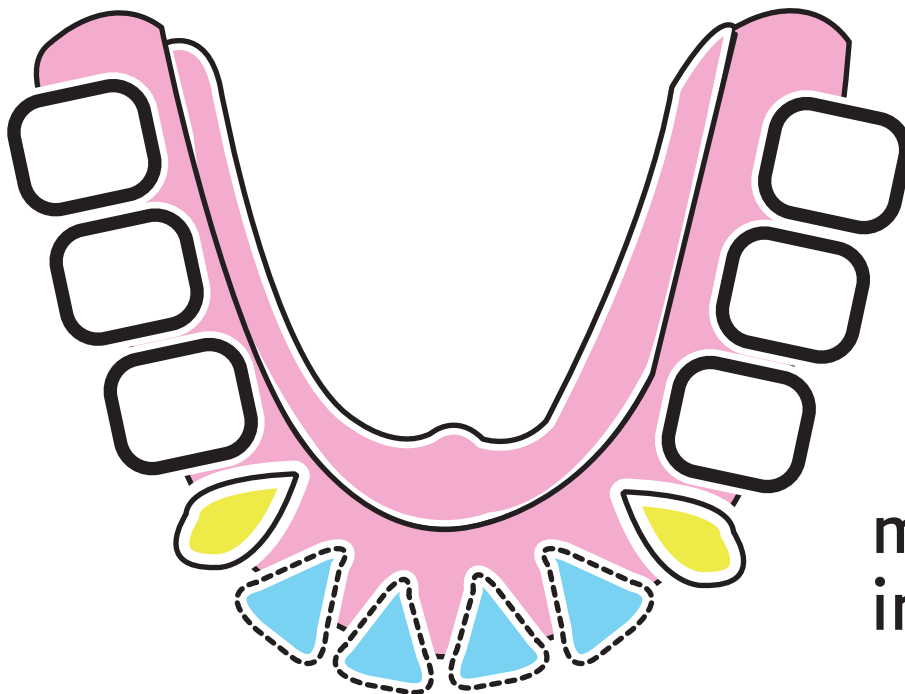

molaire

canine



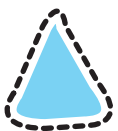

incisive

La dentition d'un adulte



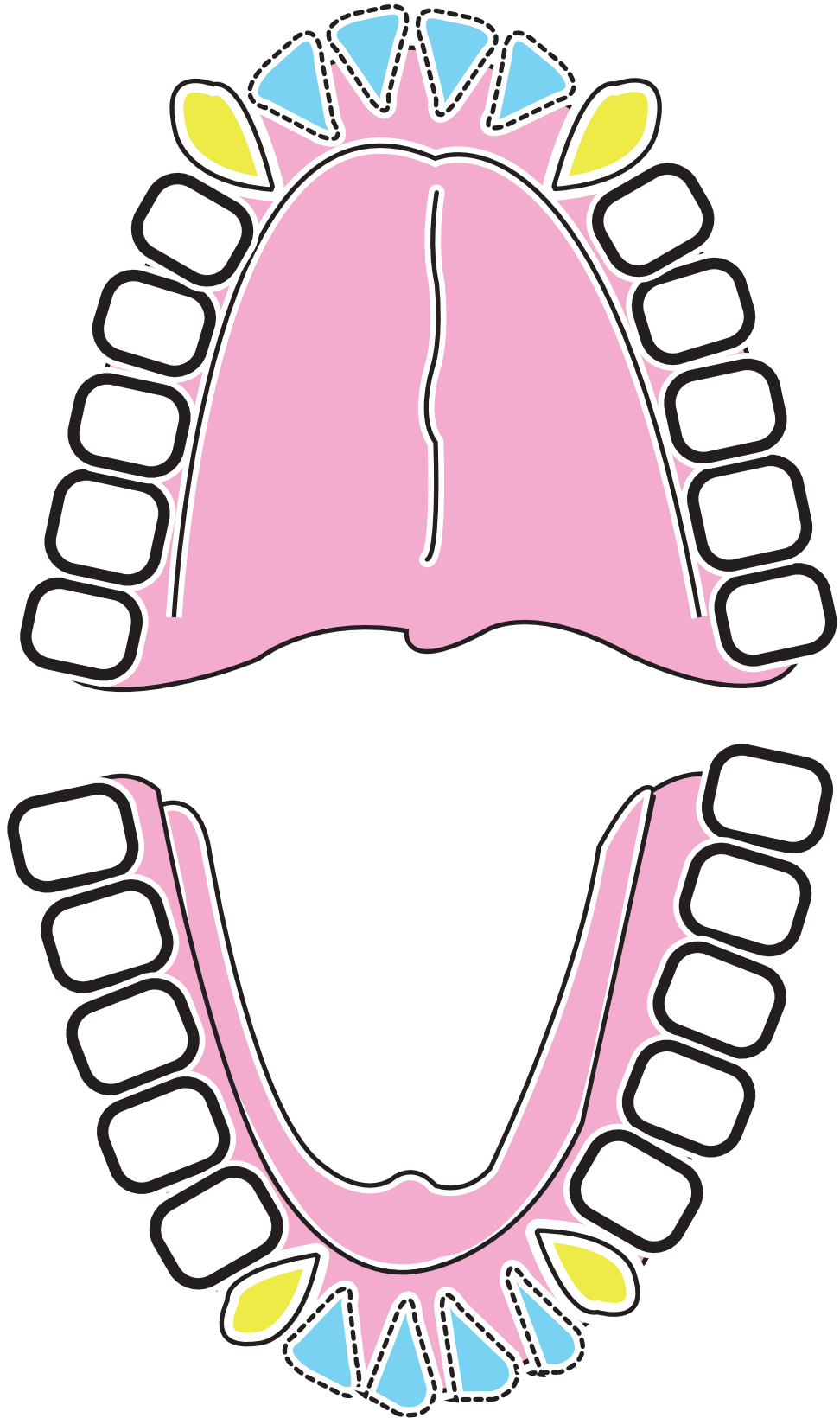

molaire



canine



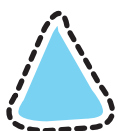

incisive